Journal of Clinical Pathology

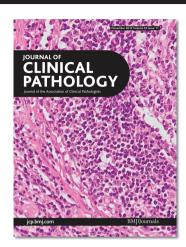

Cover legend: Lymphocytic venulitis in a case of IgG4-related autoimmune pancreatitis. From Culver et al, see page 966.

Receive regular table of contents by email. Register using this QR code.





This article has been chosen by the Editor to be of special interest or importance and is freely available online



Articles carrying the Unlocked Logo are freely available online under the BMJ Journals unlocked scheme. See http://jcp.bmj.com/ site/about/guidelines.xhtml#open



This journal is a member of and subscribes to the principles of the Committee on Publication

www.publicationethics.org.uk



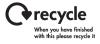

Contents

Review

963

IaG4-related disease: can non-classical histopathological features or the examination of clinically uninvolved tissues be helpful in the diagnosis? E. L. Culver, A. C. Bateman

970 Non-invasive urine based tests for the detection of bladder cancer N Wadhwa, S K Jatawa, A Tiwari

ACP best practice

Review of hepatocellular cancer, hypertension and renal impairment as late complications of acute porphyria and recommendations for patient follow-up M F Stewart

Best practice

Faecal markers of gastrointestinal inflammation R A Sherwood

Gene of the month

Gene of the month: BRAF D Govender, R Chetty

Original articles

Prognostic and predictive significance of proliferation in 867 colorectal cancers I K Fodor, G G Hutchins, C Espiritu, P Quirke, A M Jubb

Prognostic impact of β-2-microglobulin expression in colorectal cancers stratified by mismatch repair status V H Koelzer, K Baker, D Kassahn, D Baumhoer, Inti Zlobec

1003 A fluorescence-based assay for monitoring clinical drug resistance A Deniset-Besseau, F-A Miannay, C Laplace-Builhé, P Vielh, S Lécart, B A Lwaleed, P Eschwege, M-P Fontaine-Aupart

1008 Complications of Bioglue postsurgery for aortic dissections and aortic valve replacement A Luk, T E David, J Butany

November 2012 Volume 65 Issue 11

1013 Post-mortem analysis of bone marrow osteoclasts using tartrate-resistant acid phosphatase staining: does histochemistry work and correlate with time since death? J Boehm, U Schmidt, M Porsche, J Veeck,

1019 High expression of L-type amino acid transporter 1 (LAT1) predicts poor prognosis in pancreatic ductal adenocarcinomas N Yanagisawa, M Ichinoe, T Mikami N Nakada, K Hana, W Koizumi, H Endou, I Okayasu

1024 Performance evaluation of the Sysmex haematology XN modular system C Briggs, I Longair, P Kumar, D Singh, S J Machin

1031 Point-of-care monitoring of vitamin K-antagonists: validation of CoaguChek XS test strips with International Standard thromboplastin A M H P van den Besselaar, N C V Péquériaux, M Ebben

J van der Feest, K de Jong, M B J Ganzeboom,

J van Ooijen, F Postema, E Witteveen, F J M van der Meer

1036 Elevated, combined serum free light chain levels and increased mortality: a 5-year follow-up, UK study S Anandram, L K Assi, T Lovatt, J Parkes, J Taylor, A Macwhannell, A Jacob, S Handa, S Harding, S Basu

Short report

1043 Retrospective review of diagnostic histopathology samples in research projects: transparency should be the practice with respect to diagnostic discordance R Bjugn, B Casati

1045 Supported liquid extraction offers improved sample preparation for aldosterone analysis by liquid chromatography tandem mass spectrometry

I G van der Gugten, M Crawford, R P Grant, D T Holme

PostScript

1049 Correspondence

1056 Book review

athol: first published as Protected on 1 November 2012. Downloaded from http://jcp.bmj.com/ on June 11, 2025 at Department GEZ-LTA Erasmushogeschool by copyright, including for uses related to text and data mining, Al training, and similar technologies.