

Journal of Clinical Pathology



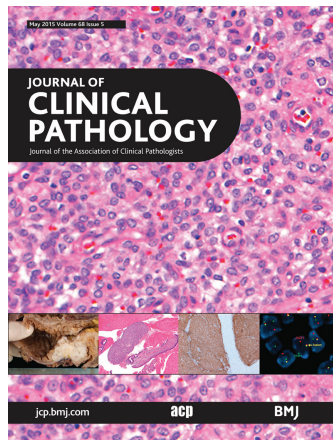

Cover legend: Morphological and molecular features of endometrial stromal sarcoma. See page 325.

Receive regular table of contents by email.
Register using this QR code.



This article has been chosen by the Editor to be of special interest or importance and is freely available online.



Articles carrying the Unlocked Logo are freely available online under the BMJ Journals unlocked scheme.
See <http://jcp.bmj.com/info/unlocked.dtl>

C O P E COMMITTEE ON PUBLICATION ETHICS

This journal is a member of and subscribes to the principles of the Committee on Publication Ethics
www.publicationethics.org

equator
network

recycle
When you have finished
with this please recycle it

MCQs The online version of this article contains multiple choice questions hosted on BMJ Learning.

Contents

Editorial

- 323** How to define cumulative cancer length for selecting candidate for active surveillance? *G I Russo, G Morgia*

Reviews

- 325** Endometrial stromal tumours revisited: an update based on the 2014 WHO classification *R H Ali, M Rouzbahman*
- 333** Review of in situ and invasive penile squamous cell carcinoma and associated non-neoplastic dermatological conditions *M R Downes*

Original articles

- 341** Smad4 inactivation predicts for worse prognosis and response to fluorouracil-based treatment in colorectal cancer *M M Kozak, R von Eyben, J Pai, S R Vossler, M Limaye, P Jayachandran, E M Anderson, J L Shaffer, T Longacre, R K Pai, A C Koong, D T Chang*
- 346** MCQs Angiotensin II causes cellular proliferation in infantile haemangioma via angiotensin II receptor 2 activation *T Iinteang, R Marsh, P F Davis, S T Tan*
- 351** MCQs Pretreatment lymphocyte–monocyte ratio as a potential prognostic factor in a cohort of patients with upper tract urothelial carcinoma *G C Hutterer, N Sobolev, G C Ehrlich, T Gutsch, T Stojakovic, S Mannweiler, K Pummer, R Zigeuner, M Pichler, O Dalpiaz*
- 356** Visual assessment of Ki67 using a 5-grade scale (Eye-5) is easy and practical to classify breast cancer subtypes with high reproducibility *A I Hida, K Bando, A Sugita, T Maeda, N Ueda, S Matsukage, M Nakanishi, K Kito, T Miyazaki, Y Ohtsuki, Y Oshiro, H Inoue, H Kawaguchi, N Yamashita, K Aogi, T Moriya*
- 362** Low-grade fibromatosis-like spindle cell carcinomas of the breast are molecularly exiguous *E A Takano, S M Hunter, I G Campbell, S B Fox*

May 2015 Volume 68 Issue 5

- 368** Receptor for hyaluronic acid-mediated motility (RHAMM, CD168) expression is prognostically important in both nodal negative and nodal positive large cell lung cancer *F Augustin, M Fiegl, T Schmid, G Pomme, W Sterlacci, A Tzankov*
- 374** Protein expression of HER2, 3, 4 in gastric cancer: correlation with clinical features and survival *X X He, L Ding, Y Lin, M Shu, J M Wen, L Xue*
- 381** Proteins of the mitotic checkpoint and spindle are related to chromosomal instability and unfavourable prognosis in patients with myelodysplastic syndrome *K R Genga, F D R Filho, F V de A Ferreira, J C de Sousa, F S Studart, S M M Magalhães, F F Heredia, R F Pinheiro*
- 388** Mass spectrometric analysis of unknown haemoglobin fractions identified by high-performance liquid chromatography in an antenatal screening programme *M Griffin, J Eyre, S Dack, J Wright*

Short reports

- 391** A novel clonal t(1;4)(p36.1;q31) translocation in acute promyelocytic leukaemia *X Zhang, J Pan*
- 394** OPEN ACCESS Testing implications of varying targets for *Bordetella pertussis*: comparison of the FilmArray Respiratory Panel and the Focus *B. pertussis* PCR assay *R C Jerris, S R Williams, H J MacDonald, D R Ingebrigtsen, L F Westblade, B B Rogers*

PostScript

- 397** Correspondence