



OPEN ACCESS

# Birt–Hogg–Dubé syndrome: clinicopathological features of the lung

Mitsuko Furuya,<sup>1</sup> Yukio Nakatani<sup>2</sup>

<sup>1</sup>Department of Molecular Pathology, Yokohama City University Graduate School of Medicine, Yokohama, Japan  
<sup>2</sup>Department of Diagnostic Pathology, Chiba University Graduate School of Medicine, Chiba, Japan

## Correspondence to

Dr Mitsuko Furuya, Department of Molecular Pathology, Yokohama City University Graduate School of Medicine, 3-9 Fukuura, Kanazawa-ku, Yokohama 236-0004, Japan; mfuruya@yokohama-cu.ac.jp

Accepted 1 November 2012

## ABSTRACT

Birt–Hogg–Dubé syndrome (BHD) is an autosomal dominant inherited disorder characterised by fibrofolliculomas, renal tumours, pulmonary cysts and pneumothorax. The pulmonary cysts and repeated episodes of pneumothorax are the clinical hallmarks for discovering families affected by the syndrome. This disorder is caused by mutations in the gene coding for folliculin (FLCN). FLCN forms a complex with FLCN-interacting protein 1 (FNIP1) and FNIP2 (also known as FNIP1), and the complex cross-talks with signalling molecules such as 5'-AMP-activated protein kinase (AMPK) and the mammalian target of rapamycin (mTOR). Heterozygous *Fln* knockout mice and rats with *Fln* gene mutations develop renal cysts, adenomas and/or carcinomas. These findings suggest that FLCN functions as a tumour suppressor that inhibits renal carcinogenesis. However, the mechanisms of the formation of pulmonary cysts and pneumothorax associated with heterozygous mutations in *FLCN* are poorly understood. Resected lung specimens from patients with BHD are often misdiagnosed by pathologists as non-specific blebs or bullae or emphysema, and patients with BHD who have pulmonary cysts and repeated pneumothorax frequently do not receive appropriate medical investigations. This review discusses the clinical and pathological features of lungs of patients with BHD, focusing on the diagnostic pathology and possible mechanisms of cyst formation.

## INTRODUCTION

Birt–Hogg–Dubé syndrome (BHD) is an inherited disorder characterised by multiple fibrofolliculomas, pulmonary cysts, pneumothorax and renal cysts and tumours. In 1977, Birt, Hogg and Dubé investigated members of a Canadian family who presented with thyroid cancers and found that some members of the kindred had fibrofollicular skin tumours that occurred in an inherited autosomal dominant pattern.<sup>1</sup> Although the familial disorder was later named the Birt–Hogg–Dubé syndrome, similar inherited skin tumours had been reported 2 years previously. The German dermatologists Hornstein and Knickenberg described a middle-aged woman and her brother who had multiple perifollicular fibromas and intestinal polyps.<sup>2</sup> They reported the detailed clinicopathological features of the siblings and suggested that the disorder was probably inherited from their father who had bilateral renal cysts and unilateral lung cysts in addition to skin tumours. Hornstein and Knickenberg called the systemic disorder 'a cutaneo-intestinal syndrome *sui generis*'.<sup>2</sup> The authors of both reports discussed the possibility of a distinctive hereditary disorder and referred to several reports on similar skin diseases that had been published before 1975.<sup>1,2</sup>

Birt *et al* commented that the histopathological features of the skin tumours described by Hornstein and Knickenberg were different from those that they had characterised. However, dermatopathologists have subsequently concluded that the fibrofolliculomas, perifollicular fibromas, trichodiscomas and acrochordons seen in patients with BHD represent a spectrum of the same skin tumour. In a recent review, Happle insisted that the works by Hornstein and Knickenberg should be recognised and proposed that the syndrome should be renamed 'Hornstein–BHD'.<sup>3</sup> We would like to comment briefly on this issue. If the syndrome is renamed, we believe that Knickenberg should also be included. There is no justification for omitting the name of the woman physician who also contributed greatly to the series of studies in the 1970s. Both Birt *et al* and Hornstein and Knickenberg referred to previous studies reporting skin tumours associated with familial occurrence or systemic disorder. It is possible that other authors concerned with crediting the investigators responsible for first reporting on patients with clinical manifestations of this syndrome may have different priorities with regard to proper attribution.

In 2001, two groups of investigators found the chromosomal location of the gene responsible for BHD.<sup>4,5</sup> One year later, Nickerson *et al* delineated the susceptibility locus of the gene on chromosome 17p11.2.<sup>6</sup> The gene was called *BHD* at first. At present, the official symbol referring to the gene is called *FLCN* (*folliculin*) (OMIM: 607273). *FLCN* consists of 14 exons (NCBI Reference Sequence: NM\_144997.5).

Among the characteristic manifestations of patients with BHD, renal cell carcinoma (RCC) is the most serious because of its poor prognosis. RCC generally occurs in adult members of a BHD-affected family and rarely affects infants and teenagers. Pulmonary cysts and pneumothorax are found occasionally in young adult patients aged 20–30 years. Skin tumours also develop around the age of 30 years, whereas RCC tends to affect middle-aged and elderly individuals with the syndrome.<sup>7</sup> It is therefore important to correctly diagnose patients who visit hospitals with repeated pneumothorax and those who have fibrofolliculomas in visible regions such as the neck and face (figure 1C,D). The pulmonary manifestations, however, are frequently misdiagnosed as spontaneous blebs, bullae or some other emphysematous condition.<sup>8–10</sup> The pathological features of the lung in patients with BHD have not been described in the major textbooks on pulmonary disease so pathologists still have problems distinguishing BHD-associated pulmonary cysts from



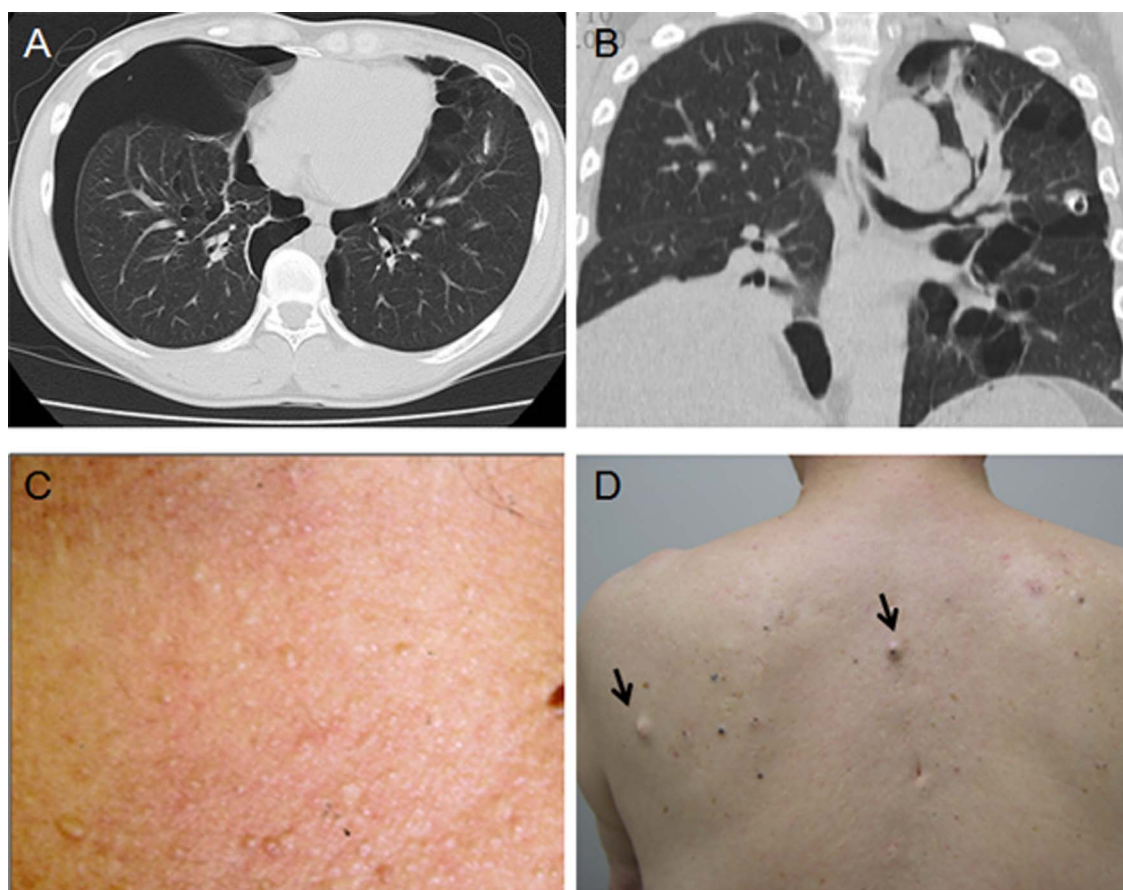

**Figure 1** Thoracic CT scans and skin tumours of patients with Birt-Hogg-Dubé syndrome. (A) A 33-year-old woman who had a pneumothorax six times showing cysts localised in the perimedial subpleura. (B) A 53-year-old woman who had a pneumothorax twice showing most of the cysts in contact with the interlobular septum. (C) A 69-year-old woman with renal cell carcinoma who had multiple skin papules on the neck. (D) A 76-year-old man with a few flat-topped fibrous papules on the back (arrows).

blebs and bullae. The mechanisms of cyst development are largely unknown. In this review we describe in detail the pathological features of the pulmonary cysts and ruptured lesions found in lung tissue of patients with BHD. Diagnostic clues and recent advances in the molecular studies of *FLCN*-mediated signalling are also presented.

### CLINICAL FEATURES OF PULMONARY CYSTS IN BHD

Epidemiological studies have demonstrated that multiple pulmonary cysts and multiple episodes of pneumothorax are frequently observed in patients with BHD.<sup>11</sup> Imaging studies using thoracic CT have found high rates of multiple pulmonary cysts in more than 80% of BHD-affected families.<sup>11–12</sup> In our practice, all 20 patients genetically diagnosed with BHD were found to have multiple pulmonary cysts on thoracic CT (figure 1A,B). Several differential diagnoses should be considered in patients who have a history of repeated pneumothorax, especially in women of reproductive age. Lymphangioleiomyomatosis (LAM) and pulmonary endometriosis should be included in the differential diagnosis. LAM tends to occur in women of reproductive age and about 30% of women with LAM have tuberous sclerosis complex (TSC),<sup>13–14</sup> which will be discussed later. Other genetic disorders such as  $\alpha$ -antitrypsin deficiency and Marfan syndrome can also be considered.

Investigating the possible association between pulmonary BHD and chronic obstructive pulmonary disease (COPD), Cho *et al* compared single nucleotide polymorphisms (SNPs) of

*FLCN*. None of those SNPs in patients with COPD were the same as the mutations previously reported for BHD, and there was no statistical association for four selected variants with the presence of COPD or emphysema-related phenotypes. Based on their results, they concluded that BHD and COPD may have distinct genetic causes.<sup>15</sup>

Thoracic CT yields findings that greatly aid in the diagnosis of BHD. Tobino *et al* summarised the detailed radiological findings of the pulmonary lesions in 12 patients with BHD.<sup>16–17</sup> Many pulmonary cysts occurred in individual patients; in a single patient with severe disease there were 407 pulmonary cysts bilaterally located in the medial and subpleural regions. The lower part of the middle zone was more frequently affected than the apex of the lung. Similar findings were reported by Ayo *et al* who reviewed five cases.<sup>18</sup> In our practice, we also observed similar radiological features in 19 patients with pulmonary cysts and/or pneumothorax who were diagnosed by genetic testing. Cysts occurring in the middle and lower lobes towards the mediastinum and intimate association of the cysts with interlobular septa and/or visceral pleura are therefore characteristic CT findings that aid in differentiating BHD lesions from LAM and other cystic pulmonary lesions.<sup>17</sup>

### PATHOLOGICAL FEATURES OF PULMONARY CYSTS

Very little information on the microscopic findings of pulmonary cysts in BHD is available.<sup>19–21</sup> Some case reports of patients with BHD have described pathological findings that were not



reliable because the lung specimens were inadequate.<sup>8–10</sup> In these reports, BHD-associated pulmonary cysts were frequently confused with blebs, bullae or other cystic air space diseases. The pathological findings previously reported were based on ruptured lesions that caused pneumothorax. Only fragmented pleural walls were resected in these cases and detailed microscopic observation was not available. These specimens had elongated visceral pleurae with hyalinised stroma and, in some specimens, the tissue included true blebs or bullae with mesothelial invagination. It was inevitable that these specimens containing BHD-associated lung lesions were found to have non-specific blebs or bullae; however, physicians and pathologists should have been sceptical about the diagnosis because

there were multiple bilateral cystic lesions, repeated clinical episodes and positive family histories. These cases should be carefully re-examined.

In unruptured pulmonary cysts associated with BHD, the cyst wall expands towards the visceral pleura and is partially incorporated into the parenchyma, interlobular septum and/or bronchovascular bundle (figure 2A). Enlarged cysts can also appear segmented by an alveolar wall and resemble a multicystic pneumatocoele and become deeply embedded in the interlobular septum (figure 2B).<sup>19</sup> The inner surface of the cyst is lined by alveolar cells immunostaining for epithelial markers and surfactant proteins (figure 2C). These epithelial cells do not show neoplastic proliferation or atypical morphology. They



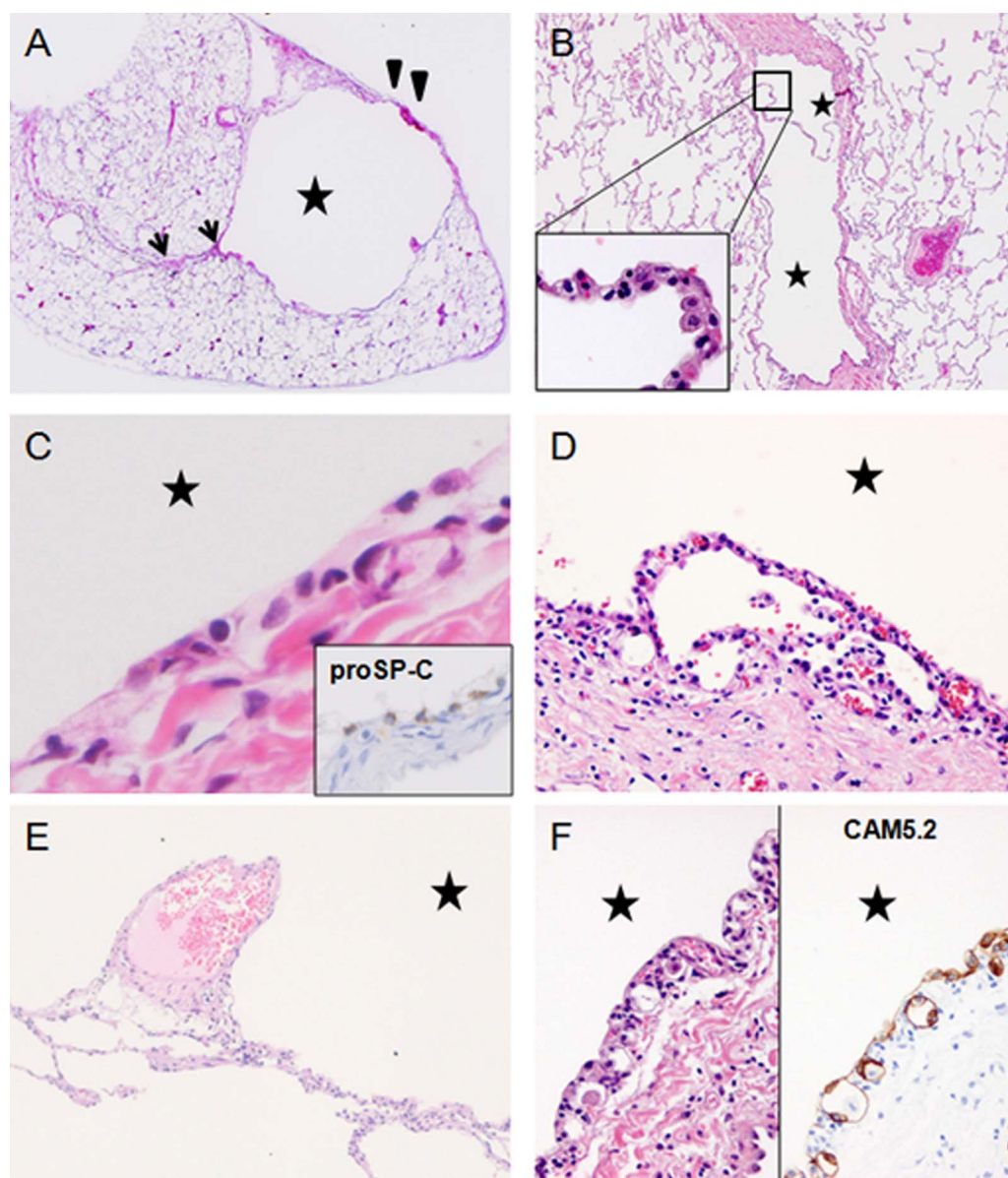

**Figure 2** Histopathological features of lungs affected by Birt-Hogg-Dubé syndrome (BHD): H&E staining of resected lungs from patients diagnosed with BHD by genetic testing. Cysts are indicated by stars. (A) A resected cyst from a 41-year-old woman. The cyst wall partially incorporates the pleura (arrowheads) and interlobular septum (arrows). (B) A double-spaced microscopic cyst from the same patient. The inner surface is lined by pneumocytes (inset) and is partially embedded in an interlobular septum (reproduced from Koga *et al*<sup>19</sup> with permission of the publisher). (C) Innermost layer of a cyst: the lining cells show neither aberrant proliferation nor pleomorphic features. They are immunostained for proSP-C, suggesting pneumocytes. (D) A few alveoli abut on the innermost layer and are anastomosed to the cyst lining cells. (E) Finger-like protrusion of a vein into the cystic space. (F) Epithelial spores lining the inner layer of the cyst wall (left), which is highlighted by immunostaining for cytokeratin CAM5.2 (right).

may be attenuated or not easily visible; however, cuboidal cells resembling type II pneumocytes are often observed in the innermost layer. Sometimes a cyst wall is partially enveloped by another wall, demonstrating the unique pattern of 'an alveolus or a few alveoli within a cyst' (figure 2D). Some cysts have veins protruding into the cystic space (figure 2E). These characteristic findings are important microscopic clues for the pathological diagnosis.<sup>20</sup> Most of the epithelium lining the cyst appears to be friable. Some epithelial tissue exfoliates from the cyst wall and some remaining tissue appears thin; detailed evaluation shows unusual alveolar architecture (figure 2D) and epithelial cells budding in the walls of the cyst in a few cases (figure 2F). These complex structures are often associated with chronic inflammatory cell infiltration of various degrees, which suggests a possible development of cysts due to inflammation. We speculate that these might resemble hamartomatous cysts that expand very slowly, modified in their structures by inflammation, and sometimes rupture, causing pneumothorax.

In pneumothorax-associated ruptured cysts and cysts before rupture, the histopathology becomes complicated because of mechanical stress and tissue remodelling with associated inflammation. Pleural thickening, interstitial bleeding and hyalinisation alter the original architecture of the cysts. After rupture, mesothelial invagination and bleb formation are frequently observed (figure 3A,B). Cuboidal cells resembling type II pneumocytes tend to be more conspicuous at this stage. These metamorphosed pleurae demonstrate the non-specific histopathology common to blebs and interfere with the correct diagnosis. We therefore suggest that surgeons who perform pulmonary wedge resections in patients suspected of having BHD should also sample cystic areas that are not ruptured. Cystic alveoli and fusion of the epithelium of the cyst to the mesenchyme are diagnostic clues to BHD-associated lung lesions even at advanced stages with inflammatory modifications. The interlobular septum in contact with the cyst is sometimes oedematous (figure 3C, arrows), which may be a result of localised disturbance of the circulation and venous stasis. Other possible causes of oedema include FLCN insufficiency, which might lead to matrix remodeling,<sup>22</sup> or angiogenic factors that increase vascular permeability (see later).

Table 1 summarises the histopathological features that help to differentiate between BHD-associated cysts and idiopathic blebs and/or bullae. Small unruptured BHD cysts generally are free of signs of inflammation and fibrosis. Histopathological observations have indicated that BHD-associated cysts are initially located very close to the interlobular septa and/or are subpleural. Some cysts, if not all, become larger and prone to rupture, leading to pneumothorax. Ruptured cysts or modified cysts before rupture are accompanied by inflammation and become indistinguishable from blebs or bullae because of pleural fibrosis and hyalinisation. These metamorphosed cyst walls, however, may still retain some of the unique features mentioned above (figure 2D,F).<sup>20</sup> Modified BHD-associated pulmonary cysts may secondarily form blebs and/or bullae, but not vice versa.

Several disorders other than blebs/bullae should be considered in the differential diagnosis of BHD-associated cysts including emphysema, infectious lung diseases, LAM and thoracic endometriosis. Immunohistochemical staining using the monoclonal antibody HMB45 for melanoma-related antigen is helpful for differentiating between LAM- and BHD-associated cysts; however, in the early stages of LAM, HMB45-positive cells are inconspicuous. Female patients with BHD who have repeated episodes of pneumothorax are more likely to be

carefully investigated than young male patients with BHD who tend to be misdiagnosed with idiopathic pneumothorax. Comprehensive information that includes clinical and family histories can alert the physician to the possibility of BHD. On the other hand, long-term smoking or long-term smoking-associated emphysematous disorder may mask the pulmonary microscopic characteristics of BHD, especially in elderly patients.

It should be noted that there is cystic lung disease of unexplained cause.<sup>23</sup> We also have had some patients who could not be diagnosed. These patients had family members with pneumothorax and/or histories of repeated episodes of pneumothorax. The radiological and histological features of the lungs of these patients were indistinguishable from the features of BHD-affected lungs; however, neither *FLCN* mutations nor intragenic deletions and duplications were identified in these patients. Investigations are needed to identify more specific diagnostic clues for diagnosing BHD in affected lungs and to understand the pathophysiology of non-BHD-associated pulmonary cysts that share some features with BHD-associated cysts.

### SYMPTOMS ASSOCIATED WITH DYSFUNCTIONAL FLCN

FLCN is regarded as a tumour suppressor and its dysfunction leads to renal carcinogenesis. However, the role of FLCN in human pulmonary cysts is poorly understood. *Flcn*<sup>+/-</sup> rodent models for BHD are not good for demonstrating pulmonary cysts.<sup>24 25</sup> A lung-targeted *Flcn*-depleted animal model has not yet been developed. Sequence analysis of *FLCN* from microdissected fibrofolliculomas demonstrated a heterozygous pattern,<sup>26</sup> but *FLCN* in the pulmonary cysts of patients with BHD has not been characterised because the cells lining the cysts do not show neoplastic proliferation and the numbers of epithelial cells are too small for analysis. A histological study using in situ hybridisation reported that *FLCN* mRNA was detectable in stromal cells and type I pneumocytes in the lungs of patients with BHD.<sup>27</sup> In our immunohistochemical study, macrophages, pneumocytes and even the cells lining the cysts of BHD-affected lungs stained positive for FLCN,<sup>19 20</sup> whereas there were many unstained RCC cells in BHD-affected kidneys.<sup>20</sup> These data suggest that FLCN in pulmonary cysts probably displays haploinsufficiency.

Little is known about the metachronicity of pulmonary cyst development. Many cysts appear to remain unruptured because the frequency of pneumothorax in elderly patients with BHD is not as high as the frequency of pneumothorax in middle-aged patients. Thus, some cysts may evolve continually and rupture at different points in time. Alternatively, abnormal epithelial/mesenchymal interactions may weaken the extracellular matrix of the visceral pleura leading to a pneumothorax-prone condition. BHD-associated skin tumours demonstrate proliferation of mesenchymal cells in addition to extension of the follicular epithelium, indicating that dysfunctional FLCN affects both cell types. *FLCN* mRNA is detectable in both the epidermal and stromal components of the skin.<sup>27</sup> Additional studies are needed for better understanding of the budding and development of pulmonary cysts and the process of pneumothorax formation in patients with BHD.

Studies of BHD rodent models have elucidated the importance of FLCN in renal carcinogenesis. *Flcn*-null mice and rats are embryonic lethal, and *Flcn* heterozygous knockout mice and rats with *Flcn* mutations develop renal cell adenomas and RCC.<sup>28 29</sup> Nihon rats with heterozygous *Flcn* mutations develop renal cell adenomas at around 3–4 weeks which transform to RCC when the rats are 6 months old.<sup>30</sup> The carcinoma cells of RCC in this model frequently show loss of heterozygosity of *Flcn*.





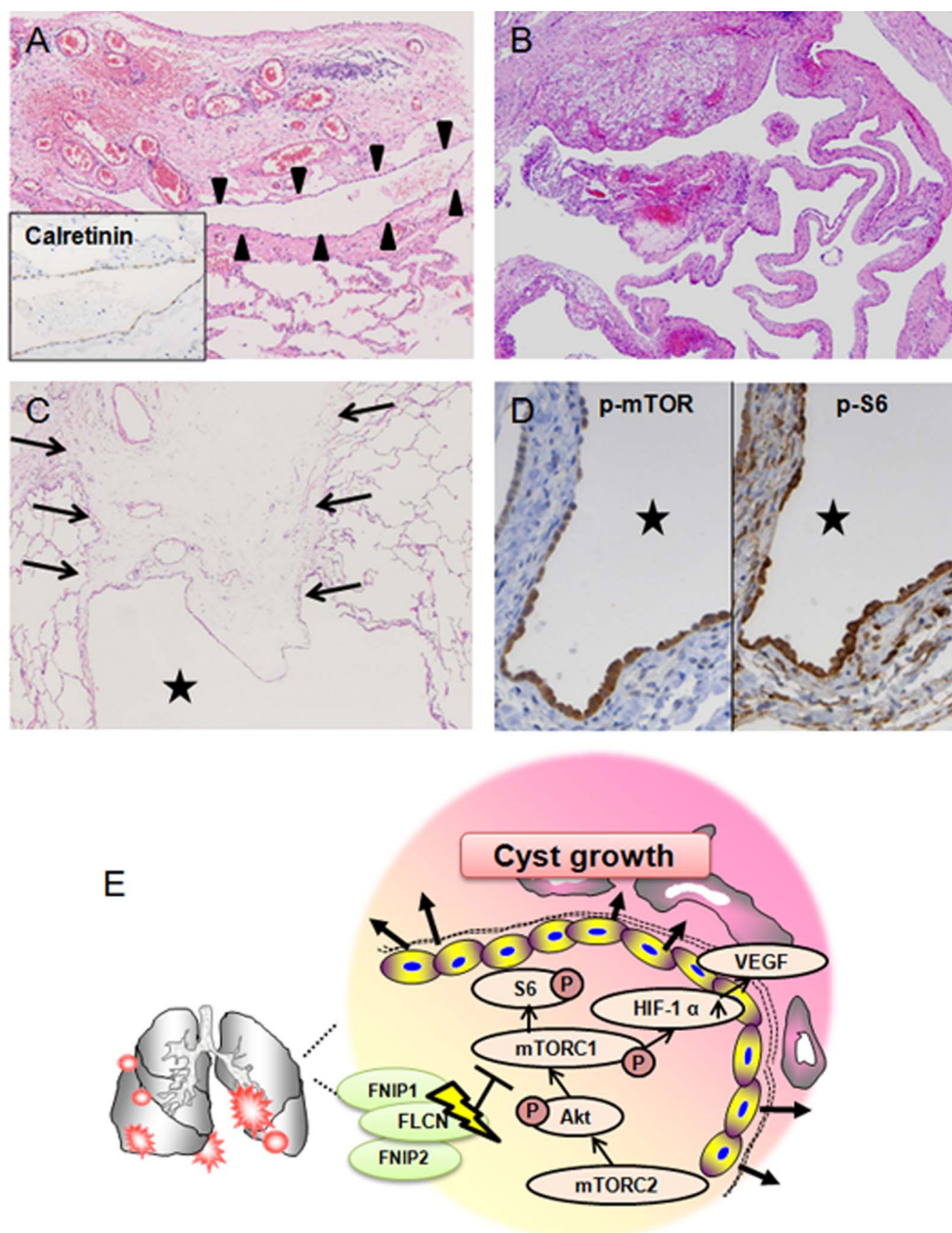

**Figure 3** Histopathological features of ruptured cysts and hypothetical mechanism of cyst growth. (A) Ruptured visceral pleura thickened with fibrosis and inflammation. Mesothelial invagination (arrowheads) is observed. Inset shows the invaginated cells immunostained for calretinin. (B) Elongated cysts form a complicated structure. (C) Interlobular septum (arrows) associated with a cyst shows oedematous features. (D) The cyst lining epithelial cells are strongly immunostained for p-mammalian target of rapamycin (mTOR) (left) and p-S6 (right). (E) A hypothetical signalling pathway involved in pulmonary cyst growth. Folliculin insufficiency in cyst composing cells leads to mTOR activation and accelerates downstream molecules such as p-S6 and vascular endothelial growth factor (VEGF). FNIP, FLCN-interacting protein; HIF-1 $\alpha$ , hypoxia-inducible factor 1 $\alpha$ ; mTORC1 and 2, mTOR complex 1 and 2.

Somatic second hit mutations of *Flcn* have been found in RCC of patients with BHD.<sup>31</sup> The BHD<sup>f/d</sup>/KSP-Cre mouse has kidney epithelium-specific depletion of *Flcn*, develops polycystic tubules within 2 weeks after birth and dies at 3 weeks from renal failure.<sup>32</sup> These results indicate that FLCN works as a tumour suppressor and also as a possible regulator of cystic remodelling.

In heterozygous *Flcn* knockout mice (*Flcn*<sup>+/-</sup> mice), adenocarcinoma and adenoma of the lung are detected sporadically.<sup>24</sup>

A few human cases of low-grade atypical adenomatous hyperplasia and lung carcinomas have been reported,<sup>7 18</sup> and we also had a patient who developed bronchioloalveolar carcinoma with multiple pulmonary cysts (figure 4). There is a recent report of a 50-year-old man with BHD who was found to have a 12 mm histiocytoma in the lung plus multiple cysts and pneumothorax.<sup>33</sup> It is unknown whether the lung carcinoma and other types of lung tumours in patients with BHD are associated with FLCN haploinsufficiency. Long-term

**Table 1** Comparison of the lung cystic lesions between Birt–Hogg–Dubé syndrome (BHD) and blebs/bullae

	BHD (primary cyst)	BHD (modified cyst)	Idiopathic blebs and bullae
Location	Lower lobes/perimediastinum	Lower lobes/perimediastinum	Upper lobes/apex
Number	A few to multiple	A few to multiple	One or a few
Basic structure	Alveolar cysts/partially fused to pleura	Elongated pleura/alveolus or a few alveoli within a cyst	Intrapleural and/or parenchymal air spaces/destroyed alveoli
Lining cells	Often attenuated/flattened respiratory epithelium	Often type II pneumocyte -like cuboidal cells	No or incomplete epithelial lining/destroyed alveoli
Stroma	No fibrosis	Common fibrosis	Common fibrosis
Mesothelial invagination	No	Often	Often
Inflammation	None to mild	Mild to moderate	Moderate
Pneumothorax	Not yet	Often	Often



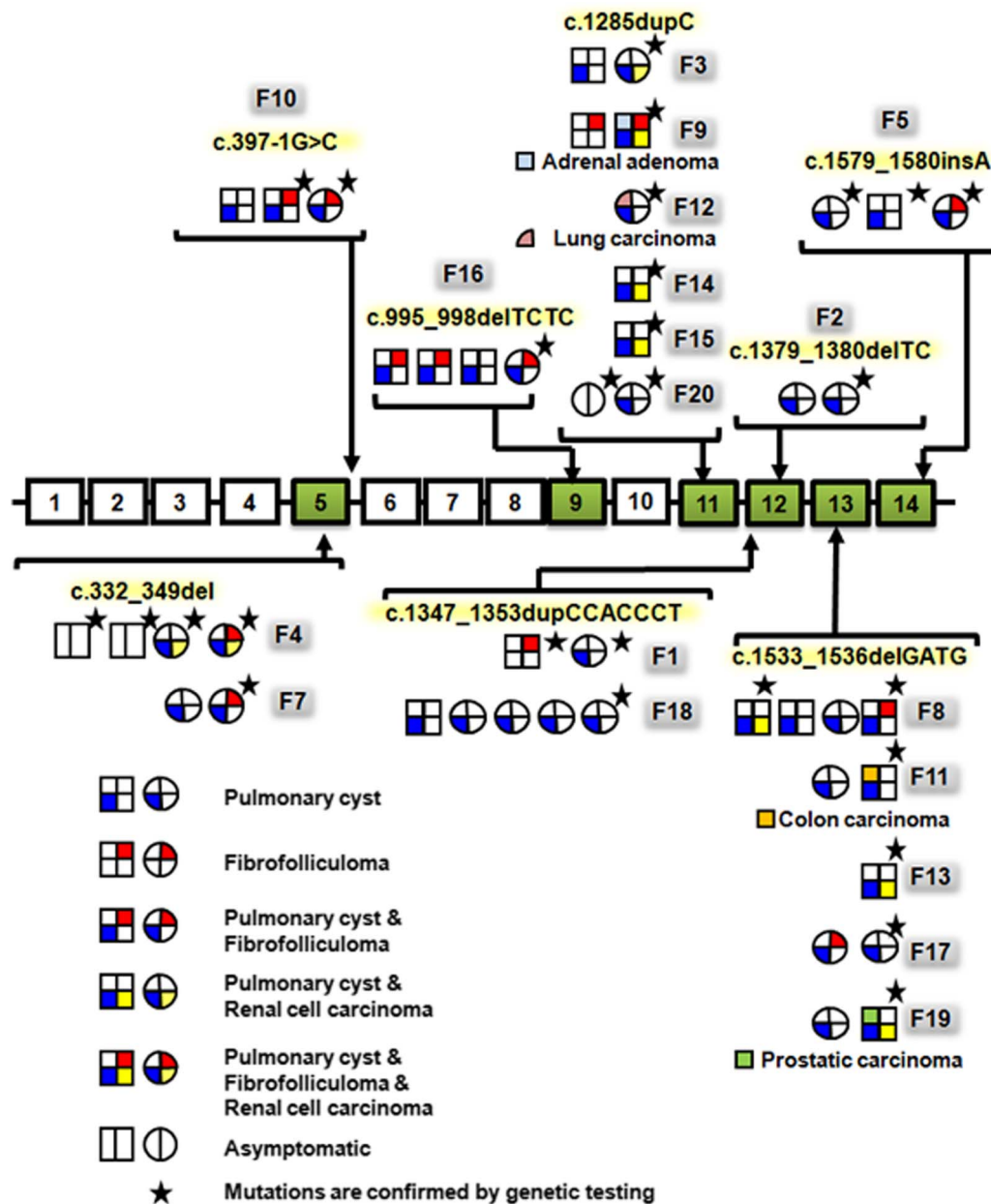

**Figure 4** Schemes of mutation patterns of 19 Asian families with Birt–Hogg–Dubé syndrome (BHD). The responsible mutation sites of the 19 Asian families are indicated. F6 is excluded because genetic testing was done in another institute. F5 is Taiwanese and the others are Japanese families with BHD. The most frequent mutations are 4 bp deletion in exon 13 (c.1533\_1536delGATG) and duplication of cytosine in exon 11 (c.1285dupC).

prospective studies are needed to elucidate whether neoplastic changes in the lung can occur.

### FLCN-ASSOCIATED SIGNALLING PATHWAYS

FLCN is involved in the mammalian target of rapamycin (mTOR) signalling pathway.<sup>34</sup> Recent studies revealed that FLCN forms a complex with two associated proteins. Baba *et al* identified the first binding protein of FLCN in 2006 and called it FLCN-interacting protein 1 (FNIP1). In 2008, they and other investigators identified a novel FNIP1 homologue, FNIP2 (also known as FNIP1).<sup>35–36</sup> The FLCN complex interacts with 5'-AMP-activated protein kinase (AMPK)<sup>34–36</sup> and regulates mTOR signalling. High levels of dysregulated mTOR activity are associated with several systemic syndromes including TSC. The complex of hamartin (TSC1) and tuberlin (TSC2) interact with AMPK and mTOR, and mutations in TSC1 or TSC2 lead to uncontrolled cell growth.<sup>37</sup> TSC is associated with characteristic neoplasms such as neurofibromas in the skin, angiomyolipoma in the kidney and LAM in the lung. Other mTOR-associated hamartoma syndromes include Peutz–Jegers syndrome and Cowden's disease in which respective heterozygous mutations in *STK11/LKB1* and *PTEN* lead to hamartomatous colorectal polyps. BHD syndrome, TSC and the other mTOR-associated disorders have in common conditions such as multiple skin tumours and hereditary tumours and hamartomas which are associated with haploinsufficiency of the corresponding gene products. It is not completely understood whether the FLCN complex plays a role in mTOR signalling similar to the role of TSC1 and TSC2.

Both inhibitory and stimulatory effects of FLCN on mTOR complex 1 (mTORC1) have been seen, depending on the experimental design of the study,<sup>24 28 32 35 36</sup> which indicates that the function of FLCN in mTOR signalling may be dependent on context.<sup>25</sup> We have shown that the cells lining pulmonary cysts stain positively for phospho-mTOR and phospho-S6 expression (figure 3D).<sup>20</sup> We also found that hypoxia-inducible factor 1 $\alpha$  and vascular endothelial growth factor (VEGF) were immunostained strongly in lung specimens from patients with BHD (unpublished observation). Although statistical validation of a sufficient number of patients is not yet available, the results of our histopathological investigations suggest that mTOR signalling is accelerated in the cells lining pulmonary cysts, and that downstream molecules such as S6 protein and VEGF contribute to the development of cysts under conditions of FLCN haploinsufficiency (figure 3E). Recent studies have elucidated the suppressor activity of FLCN in the regulation of transcription factor E3 and transforming growth factor  $\beta$  which are widely involved in tumorigenesis and apoptosis.<sup>38–39</sup> Further investigations of the molecular mechanisms involved in the formation of pulmonary cysts and rupture are needed.

### FLCN MUTATIONS

In 2009, more than 50 germline mutations were reported from families affected by BHD<sup>40</sup> and, at present, over 100 have been reported. The C<sub>8</sub> tract in exon 11 is the most frequently affected site; duplication of cytosine (C<sub>9</sub>) and deletion (C<sub>7</sub>) have both been reported. A statistical association between mutations and clinical manifestations has not been clarified. Differential phenotypes are often observed in family members with BHD, and not all the members will develop RCC.<sup>19</sup> Painter *et al* reported that all 24 affected members of a Finnish kindred had multiple pulmonary cysts on thoracic CT.<sup>41</sup> They

suggested that a 4 bp deletion in exon 4 (c.235\_238delTCGG) causes pulmonary cysts with 100% penetrance. Toro *et al* investigated 189 patients with BHD with pulmonary cysts and pneumothorax and found that patients with *FLCN* mutations in exons 9 and 12 had pneumothorax more frequently than patients with *FLCN* mutations in other exons.<sup>12</sup> Schmidt *et al* suggested that patients with cytosine deletion in the C<sub>8</sub> tract of exon 11 (c.1285delC) may have a lower risk of developing RCC than individuals with cytosine duplication in the C<sub>8</sub> tract (c.1285dupC).<sup>42</sup> RCC tends to occur in elderly patients with BHD, thus long-term follow-up survey in age-matched groups is needed.

Although not all the kinships we studied underwent thoracic CT, our data indicate that a 4 bp deletion in exon 13 (c.1533\_1536delGATG) causes pulmonary cysts with 100% penetrance (n=11 affected members from five different families; figure 4). Data are needed from more kinships to clarify statistical associations between the mutation patterns and clinical manifestations. According to the *FLCN* mutation online database (<http://www.skinenedatabase.com/>), the registered mutations are mainly from families in the USA. Kunogi *et al* summarised the mutations in Japanese pedigrees and compared them with those reported by the National Cancer Institute.<sup>43</sup> There were differences in the frequencies of mutation sites. For example, a 7 bp duplication in exon 12 (c.1347\_1353dupCCACCCT)<sup>19 43</sup> and mutations of a splice acceptor site in intron 5<sup>7 43</sup> have not been reported from American and European pedigrees.<sup>7</sup> In addition, we found a few other unique mutations in Asian pedigrees.<sup>20 44</sup> Figure 4 depicts a summary of the mutations from 19 Asian families affected by BHD (18 Japanese and 1 Taiwanese) which we analysed between 2008 and 2012. A cytosine duplication or deletion in the C<sub>8</sub> tract of exon 11 (c.1285dupC or c.1285delC) is known to be the 'hot spot' in Western patients with BHD. Mutation analyses by us<sup>20</sup> and another Japanese group<sup>43</sup> have added new information; in Japanese patients with BHD, c.1347\_1353dupCCACCCT in exon 12 and c.1533\_1536delGATG in exon 13 are the 'hot spots'.

### CONCLUSIONS AND FUTURE PROSPECTS

Around 10 years have passed since the discovery of *FLCN*.<sup>6</sup> Increasing numbers of case reports and reviews on BHD pedigrees have provided physicians with the diagnostic features of this inherited disorder.<sup>45–46</sup> However, there are still many patients who are misdiagnosed and thought to have spontaneous pneumothorax and sporadic RCC. Pneumothorax and chest pain are clinically important signs and symptoms and warrant a thorough medical examination,<sup>47</sup> and it is important to keep in mind that the onset of repeated pneumothorax generally starts at an earlier age than RCC in patients with BHD.<sup>11</sup> Pathologists should carefully distinguish pulmonary lesions associated with BHD from the lesions that occur in other emphysematous diseases. In this review we have presented the diagnostic histopathological features including the diagnostic puzzles of pulmonary cysts. Pathologists must remember that resected lesions are frequently modified by mechanical stress and post-rupture remodelling. In addition, it is not completely understood how pulmonary cysts develop under conditions of FLCN insufficiency. A better understanding of the molecular and cellular cross-talks and meta-analyses of patients with BHD are needed to develop a more precise diagnosis and better follow-up of affected families.



## Key messages

- In un-ruptured pulmonary cysts associated with Birt-Hogg-Dubé Syndrome (BHD), the cyst wall expands toward the visceral pleura and is partially incorporated into the parenchyma, interlobular septum and/or bronchovascular bundle.
- The inner surface of the cyst is lined by alveolar cells that may be attenuated or not easily visible; however, cuboidal cells resembling type II pneumocytes are often observed.
- In pneumothorax-associated cysts, the histopathology becomes complicated because of mechanical stress and tissue remodeling with inflammation.

**Acknowledgements** The authors thank members of the molecular pathology laboratory at the Yokohama City University Graduate School of Medicine for assistance, Dr R Tanaka and Dr T Matsuzawa for sequence analysis and other BHD-Net members for clinical data.

**Funding** This work is supported by Grants-in-Aid for Scientific Research (MF and YN) (Grant No. 24590408).

**Competing interests** None.

**Provenance and peer review** Not commissioned; externally peer reviewed.

**Open Access** This is an Open Access article distributed in accordance with the Creative Commons Attribution Non Commercial (CC BY-NC 3.0) license, which permits others to distribute, remix, adapt, build upon this work non-commercially, and license their derivative works on different terms, provided the original work is properly cited and the use is non-commercial. See: <http://creativecommons.org/licenses/by-nc/3.0/>

## REFERENCES

- Birt AR, Hogg GR, Dube WJ. Hereditary multiple fibrofolliculomas with trichodiscomas and acrochordons. *Arch Dermatol* 1977;**113**:1674–7.
- Hornstein OP, Knickenberg M. Perifollicular fibromatosis cutis with polyps of the colon: a cutaneo-intestinal syndrome sui generis. *Arch Dermatol Res* 1975;**253**:161–75.
- Happle R. Hornstein-Birt-Hogg-Dube syndrome: a renaming and reconsideration. *Am J Med Genet A* 2012;**158A**:1247–51.
- Khoo SK, Bradley M, Wong FK, et al. Birt-Hogg-Dube syndrome: mapping of a novel hereditary neoplasia gene to chromosome 17p12-q11.2. *Oncogene* 2001;**20**:5239–42.
- Schmidt LS, Warren MB, Nickerson ML, et al. Birt-Hogg-Dube syndrome, a genodermatosis associated with spontaneous pneumothorax and kidney neoplasia, maps to chromosome 17p11.2. *Am J Hum Genet* 2001;**69**:876–82.
- Nickerson ML, Warren MB, Toro JR, et al. Mutations in a novel gene lead to kidney tumors, lung wall defects, and benign tumors of the hair follicle in patients with the Birt-Hogg-Dube syndrome. *Cancer Cell* 2002;**2**:157–64.
- Gunji Y, Akiyoshi T, Sato T, et al. Mutations of the Birt Hogg Dube gene in patients with multiple lung cysts and recurrent pneumothorax. *J Med Genet* 2007;**44**:588–93.
- Butnor KJ, Guinee DG Jr. Pleuropulmonary pathology of Birt-Hogg-Dube syndrome. *Am J Surg Pathol* 2006;**30**:395–9.
- Graham RB, Nolasco M, Peterlin B, et al. Nonsense mutations in folliculin presenting as isolated familial spontaneous pneumothorax in adults. *Am J Respir Crit Care Med* 2005;**172**:39–44.
- Pittet O, Christodoulou M, Staneczek O, et al. Diagnosis of Birt-Hogg-Dube syndrome in a patient with spontaneous pneumothorax. *Ann Thorac Surg* 2006;**82**:1123–5.
- Zbar B, Alvord WG, Glenn G, et al. Risk of renal and colonic neoplasms and spontaneous pneumothorax in the Birt-Hogg-Dube syndrome. *Cancer Epidemiol Biomarkers Prev* 2002;**11**:393–400.
- Toro JR, Pautler SE, Stewart L, et al. Lung cysts, spontaneous pneumothorax, and genetic associations in 89 families with Birt-Hogg-Dube syndrome. *Am J Respir Crit Care Med* 2007;**175**:1044–53.
- Harari S, Torre O, Moss J. Lymphangioleiomyomatosis: what do we know and what are we looking for? *Eur Respir Rev* 2011;**20**:34–44.
- Juvel SC, McCormack FX, Kwiatkowski DJ, et al. Molecular pathogenesis of lymphangioleiomyomatosis: lessons learned from orphans. *Am J Respir Cell Mol Biol* 2007;**36**:398–408.
- Cho MH, Klanderma BJ, Litonjua AA, et al. Folliculin mutations are not associated with severe COPD. *BMC Med Genet* 2008;**9**:120.
- Tobino K, Gunji Y, Kurihara M, et al. Characteristics of pulmonary cysts in Birt-Hogg-Dube syndrome: thin-section CT findings of the chest in 12 patients. *Eur J Radiol* 2011;**77**:403–9.
- Tobino K, Hirai T, Johkoh T, et al. Differentiation between Birt-Hogg-Dube syndrome and lymphangioleiomyomatosis: quantitative analysis of pulmonary cysts on computed tomography of the chest in 66 females. *Eur J Radiol* 2011;**77**:403–9.
- Ayo DS, Aughenbaugh GL, Yi ES, et al. Cystic lung disease in Birt-Hogg-Dube syndrome. *Chest* 2007;**132**:679–84.
- Koga S, Furuya M, Takahashi Y, et al. Lung cysts in Birt-Hogg-Dube syndrome: histopathological characteristics and aberrant sequence repeats. *Pathol Int* 2009;**59**:720–8.
- Furuya M, Tanaka R, Koga S, et al. Pulmonary cysts of Birt-Hogg-Dube syndrome: a clinicopathologic and immunohistochemical study of 9 families. *Am J Surg Pathol* 2012;**36**:589–600.
- Koga S, Furuya M, Nakatani Y [Birt-Hogg-Dube syndrome]. *Nihon Rinsho* 2010;**68**:361–9.
- Hayashi M, Takayanagi N, Ishiguro T, et al. Birt-Hogg-Dube syndrome with multiple cysts and recurrent pneumothorax: pathological findings. *Intern Med* 2010;**49**:2137–42.
- Rowan C, Hansell DM, Renzoni E, et al. Diffuse cystic lung disease of unexplained cause with coexistent small airway disease: a possible causal relationship? *Am J Surg Pathol* 2012;**36**:228–34.
- Hartman TR, Nicolas E, Klein-Szanto A, et al. The role of the Birt-Hogg-Dube protein in mTOR activation and renal tumorigenesis. *Oncogene* 2009;**28**:1594–604.
- Hudson V, Sabourin S, Dydensborg AB, et al. Renal tumour suppressor function of the Birt-Hogg-Dube syndrome gene product folliculin. *J Med Genet* 2010;**47**:182–9.
- van Steensel MA, Verstraeten VL, Frank J, et al. Novel mutations in the BHD gene and absence of loss of heterozygosity in fibrofolliculomas of Birt-Hogg-Dube patients. *J Invest Dermatol* 2007;**127**:588–93.
- Warren MB, Torres-Cabala CA, Turner ML, et al. Expression of Birt-Hogg-Dube gene mRNA in normal and neoplastic human tissues. *Mod Pathol* 2004;**17**:998–1011.
- Hasumi Y, Baba M, Ajima R, et al. Homozygous loss of BHD causes early embryonic lethality and kidney tumor development with activation of mTORC1 and mTORC2. *Proc Natl Acad Sci USA* 2009;**106**:18722–7.
- Okimoto K, Sakurai J, Kobayashi T, et al. A germ-line insertion in the Birt-Hogg-Dube (BHD) gene gives rise to the Nihon rat model of inherited renal cancer. *Proc Natl Acad Sci USA* 2004;**101**:2023–7.
- Kouchi M, Okimoto K, Matsumoto I, et al. Natural history of the Nihon (Bhd gene mutant) rat, a novel model for human Birt-Hogg-Dube syndrome. *Virchows Arch* 2006;**448**:463–71.
- Vocke CD, Yang Y, Pavlovich CP, et al. High frequency of somatic frameshift BHD gene mutations in Birt-Hogg-Dube-associated renal tumors. *J Natl Cancer Inst* 2005;**97**:931–5.
- Baba M, Furihata M, Hong SB, et al. Kidney-targeted Birt-Hogg-Dube gene inactivation in a mouse model: Erk1/2 and Akt-mTOR activation, cell hyperproliferation, and polycystic kidneys. *J Natl Cancer Inst* 2008;**100**:140–54.
- Tomassetti S, Carloni A, Chilosì M, et al. Pulmonary features of Birt-Hogg-Dube syndrome: cystic lesions and pulmonary histiocytoma. *Respir Med* 2011;**105**:768–74.
- Baba M, Hong SB, Sharma N, et al. Folliculin encoded by the BHD gene interacts with a binding protein, FNIP1, and AMPK, and is involved in AMPK and mTOR signaling. *Proc Natl Acad Sci USA* 2006;**103**:15552–7.
- Hasumi H, Baba M, Hong SB, et al. Identification and characterization of a novel folliculin-interacting protein FNIP2. *Gene* 2008;**415**:60–7.
- Takagi Y, Kobayashi T, Shiono M, et al. Interaction of folliculin (Birt-Hogg-Dube gene product) with a novel Fnip1-like (FnipL/Fnip2) protein. *Oncogene* 2008;**27**:5339–47.
- Inoki K, Corradetti MN, Guan KL. Dysregulation of the TSC-mTOR pathway in human disease. *Nat Genet* 2005;**37**:19–24.
- Cash TP, Gruber JJ, Hartman TR, et al. Loss of the Birt-Hogg-Dube tumor suppressor results in apoptotic resistance due to aberrant TGF-beta-mediated transcription. *Oncogene* 2011;**30**:2534–46.
- Hong SB, Oh H, Valera VA, et al. Tumor suppressor FLCN inhibits tumorigenesis of a FLCN-null renal cancer cell line and regulates expression of key molecules in TGF-beta signaling. *Mol Cancer* 2010;**9**:160.
- Wei MH, Blake PW, Shevchenko J, et al. The folliculin mutation database: an online database of mutations associated with Birt-Hogg-Dube syndrome. *Hum Mutat* 2009;**30**:E880–90.
- Painter JN, Tapanainen H, Somer M, et al. A 4-bp deletion in the Birt-Hogg-Dube gene (FLCN) causes dominantly inherited spontaneous pneumothorax. *Am J Hum Genet* 2005;**76**:522–7.



42. **Schmidt LS**, Nickerson ML, Warren MB, *et al.* Germline BHD-mutation spectrum and phenotype analysis of a large cohort of families with Birt-Hogg-Dube syndrome. *Am J Hum Genet* 2005;**76**:1023–33.
43. **Kunogi M**, Kurihara M, Ikegami TS, *et al.* Clinical and genetic spectrum of Birt-Hogg-Dube syndrome patients in whom pneumothorax and/or multiple lung cysts are the presenting feature. *J Med Genet* 2010;**47**:281–7.
44. **Nagashima Y**, Furuya M, Gotohda H, *et al.* FLCN gene-mutated renal cell neoplasms: mother and daughter cases with a novel germline mutation. *Int J Urol* 2012;**19**:468–70.
45. **Menko FH**, van Steensel MA, Giraud S, *et al.* Birt-Hogg-Dube syndrome: diagnosis and management. *Lancet Oncol* 2009;**10**:1199–206.
46. **Reese E**, Sluzevich J, Kluijdt I, *et al.* Birt-Hogg-Dube syndrome. *Cancer syndromes*. Bethesda, MD: National Center for Biotechnology Information (US); 1 September 2009. <http://www.ncbi.nlm.nih.gov/books/NBK45326/> (accessed 15 Oct 2012).
47. **Toro JR**, Wei MH, Glenn GM, *et al.* BHD mutations, clinical and molecular genetic investigations of Birt-Hogg-Dube syndrome: a new series of 50 families and a review of published reports. *J Med Genet* 2008;**45**:321–31.